

CORONALS

NSC 4119

Created By: Kayla Gilley

STRUCTURES YOU SHOULD KNOW

- 3rd ventricle
- Amygdala
- Anterior commissure
- Anterior perforated substance
- Corpus callosum
- Callosal sulcus
- Caudate
- Cerebral peduncles
- Cingulate gyrus
- Cingulate sulcus
- Claustrum
- Corona radiata
- Corpus callosum
- Diagonal band of Broca
- External capsule
- ~~External medullary lamina~~
- Fimbria Fornix
- Globus pallidus
- Habenula
- ~~Habenulo-interpeduncular tract~~
- Hippocampus
- Hypothalamus
- Internal capsule
- ~~Lateral fissure~~
- Lateral geniculate nucleus
- Lateral olfactory stria
- Lateral ventricle
- ~~Lentiform nucleus~~
- Mammillary body
- ~~Mammillothalamic tract~~
- ~~Medial geniculate nucleus~~
- Optic chiasm
- ~~Parahippocampal gyrus~~
- **Pulvinar** (if you can see the habenula the dorsal thalamus becomes the pulvinar)
- Putamen
- Rhinal fissure
- Septal area
- Septum pellucidum
- Thalamus

PLATE 9

STRUCTURES:

1. CORPUS CALLOSUM
2. CORONA RADIATA
3. CINGULATE GYRUS
4. CINGULATE SULCUS
5. CINGULUM
6. INTERNAL CAPSULE
7. EXTERNAL CAPSULE
8. CAUDATE
9. PUTAMEN

*NOTE: 1-5 ARE SEEN
THROUGHOUT THE WHOLE
BRAIN

Plate 9

PLATE 9

STRUCTURES:

1. CORPUS CALLOSUM
2. CORONA RADIATA
3. CINGULATE GYRUS
4. CINGULATE SULCUS
5. CINGULUM
6. INTERNAL CAPSULE
7. EXTERNAL CAPSULE
8. CAUDATE
9. PUTAMEN

*NOTE: 1-5 ARE SEEN
THROUGHOUT THE WHOLE
BRAIN



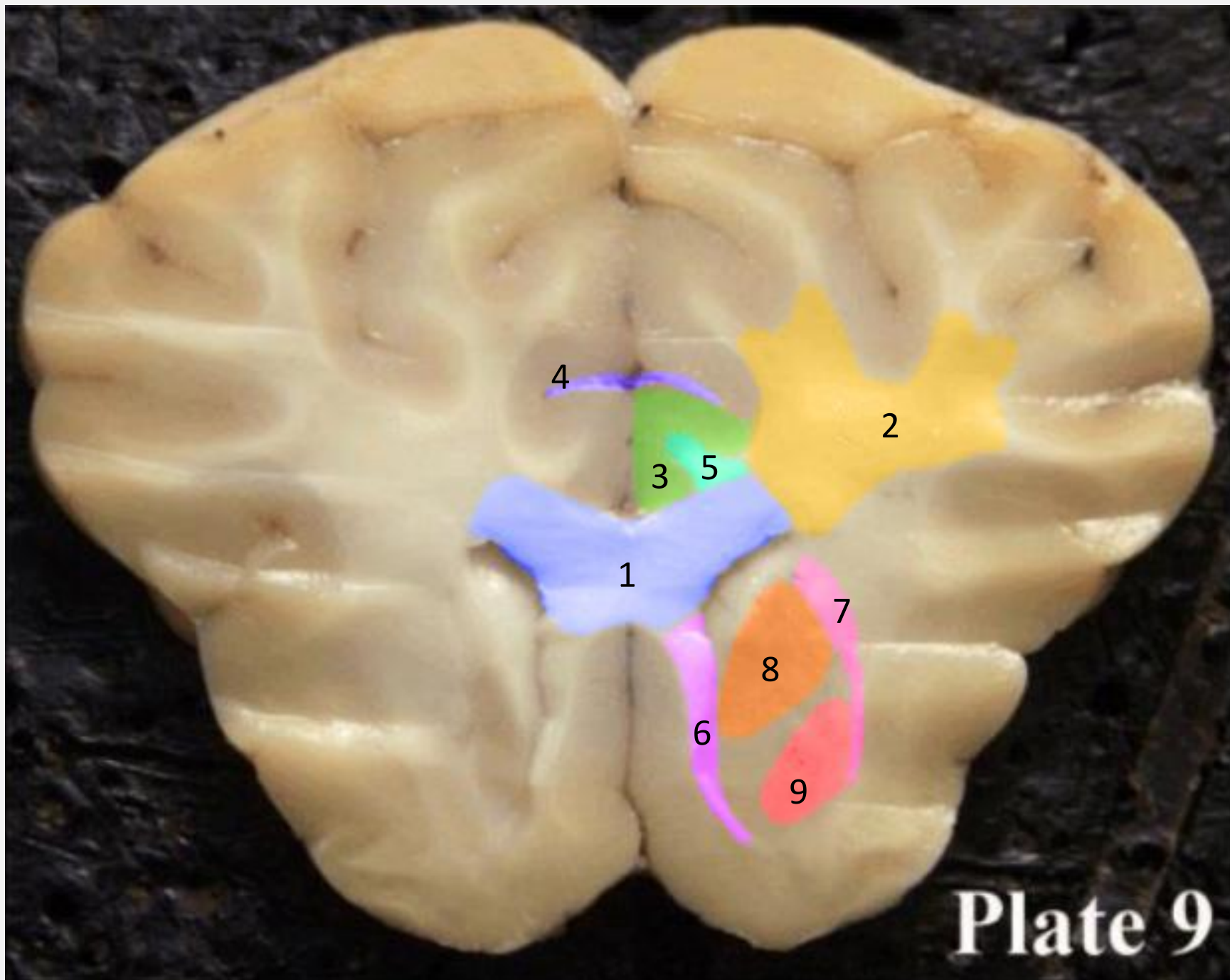

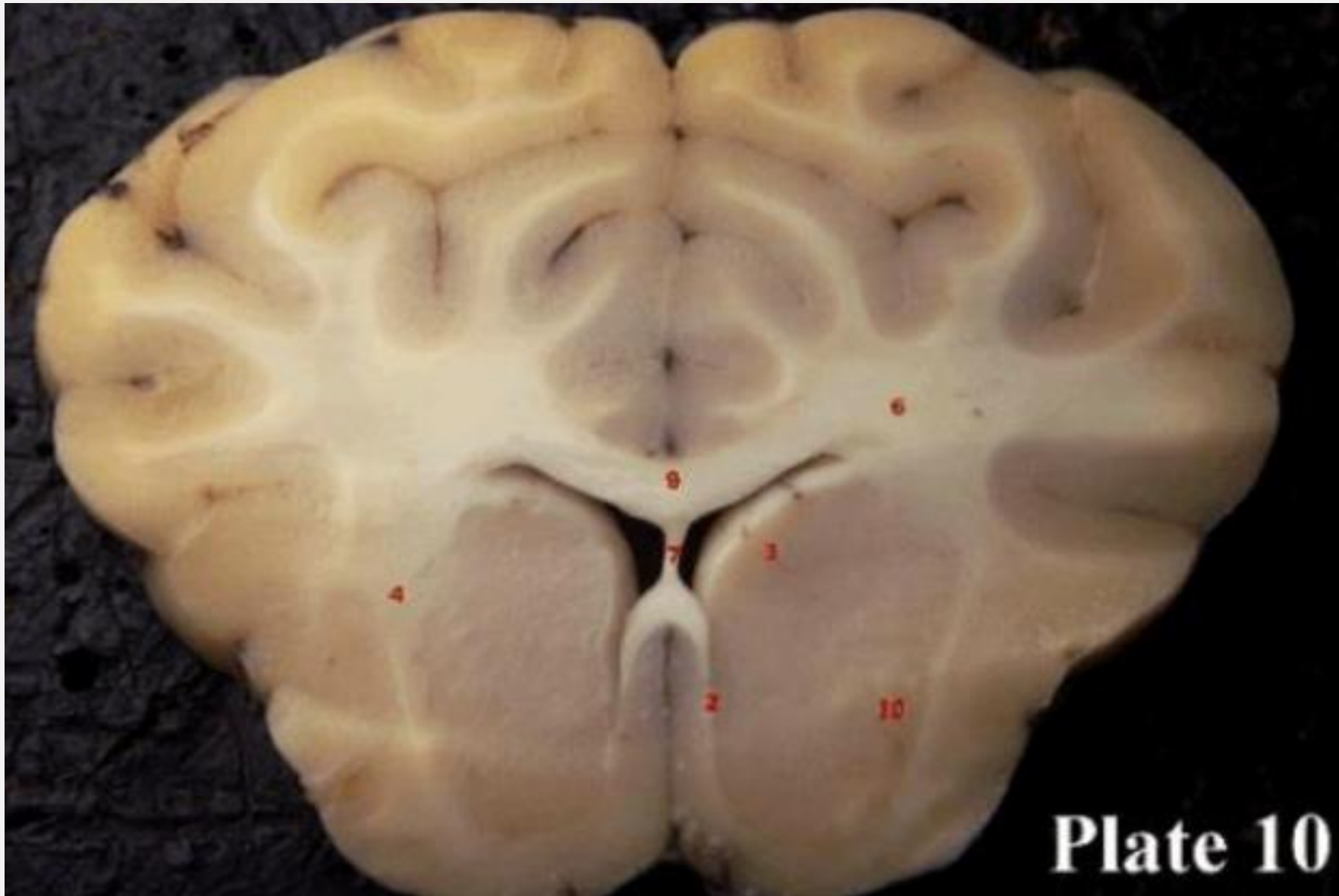

PLATE 10

STRUCTURES:

1. CORPUS CALLOSUM
2. CORONA RADIATA
3. CINGULATE GYRUS
4. CINGULATE SULCUS
5. CINGULUM
6. INTERNAL CAPSULE
7. EXTERNAL CAPSULE
8. CAUDATE
9. PUTAMEN
10. SEPTUM PELLUCIDUM
11. ANTERIOR PERFORATED SUBSTANCE

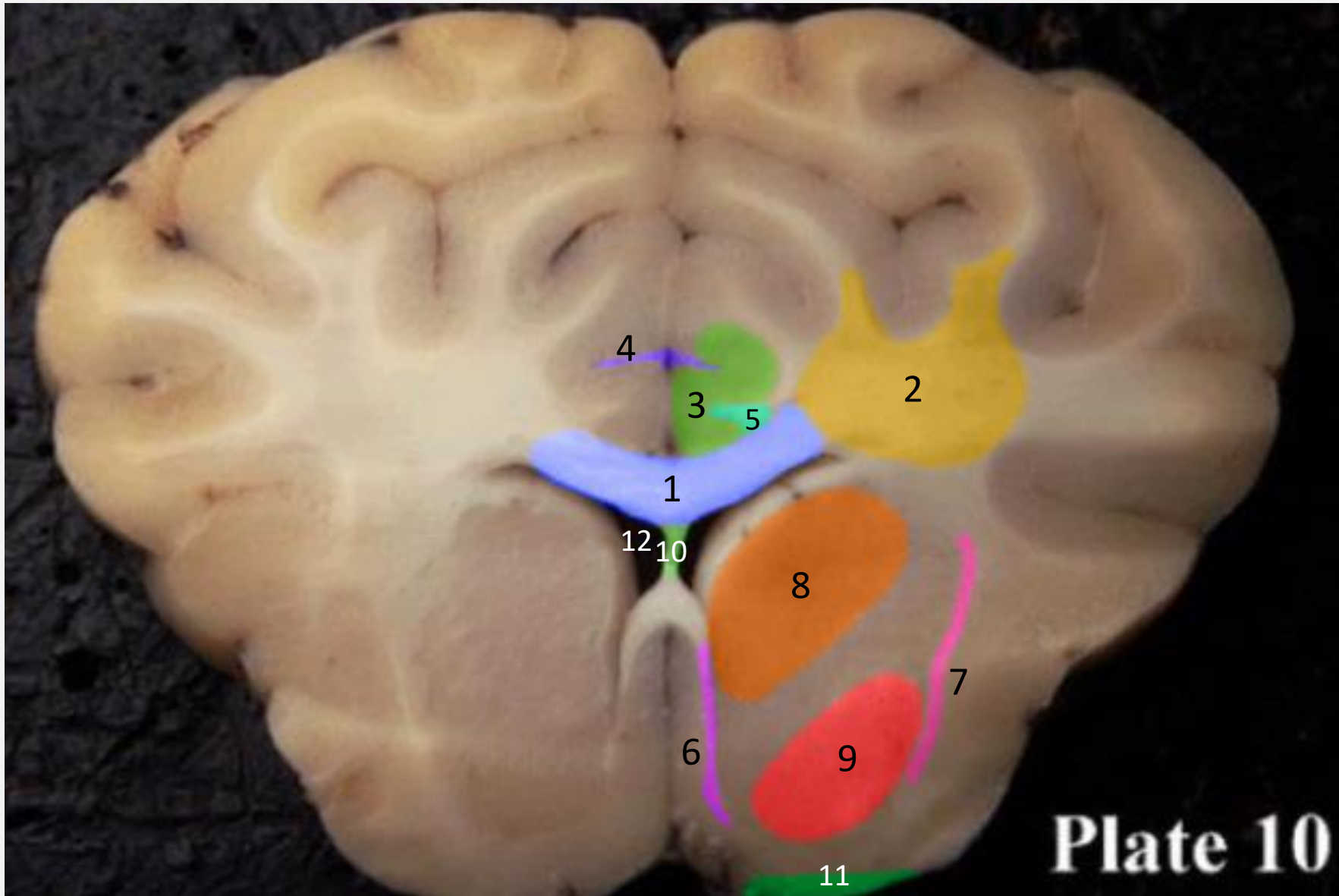

PLATE 10

STRUCTURES:

1. CORPUS CALLOSUM
2. CORONA RADIATA
3. CINGULATE GYRUS
4. CINGULATE SULCUS
5. CINGULUM
6. INTERNAL CAPSULE
7. EXTERNAL CAPSULE
8. CAUDATE
9. PUTAMEN
10. SEPTUM PELLUCIDUM
11. ANTERIOR PERFORATED SUBSTANCE
12. LATERAL VENTRICLE

PLATE II

STRUCTURES:

1. CORPUS CALLOSUM
2. CORONA RADIATA
3. CINGULATE GYRUS
4. CINGULATE SULCUS
5. CINGULUM
6. INTERNAL CAPSULE
7. EXTERNAL CAPSULE
8. EXTREME CAPSULE
9. CAUDATE
10. PUTAMEN
11. CLAUSTRUM
12. SEPTUM PELLUCIDUM
13. SEPTAL AREA
14. FORNIX
15. ANTERIOR COMMISSURE
16. GLOBUS PALLIDUS
17. OPTIC CHIASM
18. DIAGONAL BAND OF BROCA
19. LATERAL VENTRICLE

Plate 11

PLATE II

STRUCTURES:

1. CORPUS CALLOSUM
2. CORONA RADIATA
3. CINGULATE GYRUS
4. CINGULATE SULCUS
5. CINGULUM
6. INTERNAL CAPSULE
7. EXTERNAL CAPSULE
8. EXTREME CAPSULE
9. CAUDATE
10. PUTAMEN
11. CLAUSTRUM
12. SEPTUM PELLUCIDUM
13. SEPTAL AREA
14. FORNIX
15. ANTERIOR COMMISSURE
16. GLOBUS PALLIDUS
17. OPTIC CHIASM
18. DIAGONAL BAND OF BROCA
19. LATERAL VENTRICLE

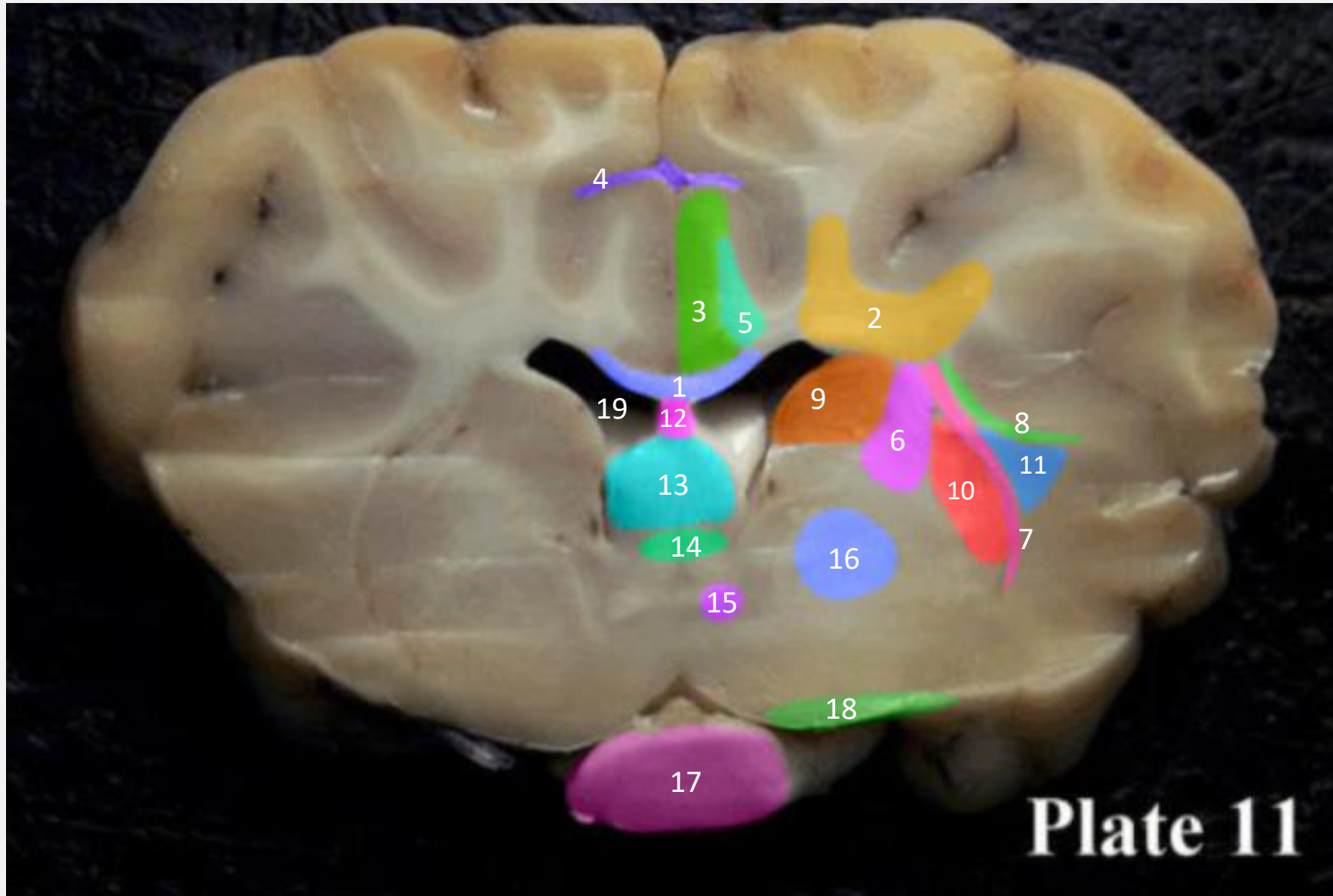

PLATE 12

STRUCTURES:

1. CORPUS CALLOSUM
2. FIMBRIA
3. CAUDATE
4. DORSAL THALAMUS
5. INTERNAL CAP.
6. PUTAMEN
7. EXTERNAL CAP.
8. CLAUSTRUM
9. EXTREME CAP.
10. FORNIX (APPEARS WHEN
SEE 3RD VENT)
11. HYPOTHALAMUS
(APPEARS WITH FORNIX)
12. OPTIC TRACT
13. AMYGDALA
14. LATERAL VENT.
15. 3RD VENT.
16. RHINAL FISSURE
17. FIMBRIA

*NOTE: SEPTUM PELL.,
CINGULUM, CORONA RADIATA,
ETC. STILL VISIBLE AND MANY
STAY VISIBLE THROUGHOUT THE
SLICES.

Plate 12

PLATE 12

STRUCTURES:

1. CORPUS CALLOSUM
2. FIMBRIA
3. CAUDATE
4. DORSAL THALAMUS
5. INTERNAL CAP.
6. PUTAMEN
7. EXTERNAL CAP.
8. CLAUSTRUM
9. EXTREME CAP.
10. FORNIX (APPEARS WHEN SEE 3RD VENT)
11. HYPOTHALAMUS (APPEARS WITH FORNIX)
12. OPTIC TRACT
13. AMYGDALA
14. LATERAL VENT.
15. 3RD VENT.
16. RHINAL FISSURE
17. FORNIX

*NOTE: SEPTUM PELL., CINGULUM, CORONA RADIATA, ETC. STILL VISIBLE AND MANY STAY VISIBLE THROUGHOUT THE SLICES.

Plate 12

PLATE 13

STRUCTURES:

1. HIPPOCAMPUS
2. FIMBRIA
3. HABENULA (NOTE, LARGER 3RD VENT. & HIPPO)
4. PULVINAR
5. LGN
6. AMYGDALA
7. MAMILLARY BODY
8. LATERAL VENT.
9. 3RD VENT.

Plate 13

PLATE 13

STRUCTURES:

1. HIPPOCAMPUS
2. FIMBRIA
3. HABENULA (NOTE, LARGER 3RD VENT. & HIPPO)
4. PULVINAR
5. LGN
6. AMYGDALA
7. MAMILLARY BODY
8. LATERAL VENT.
9. 3RD VENT.

Plate 13

PLATE 14

STRUCTURES:

1. HIPPOCAMPUS
2. FIMBRIA
3. ALVEUS
4. PINEAL BODY
5. POSTERIOR COMMISSURE
6. OPTIC TRACT
7. LGN
8. CEREBRAL PEDUNCLE
9. RHINAL FISSURE
10. LATERAL VENT.
11. CEREBRAL AQUADUCT (APPEARS WITH POSTERIOR COMM.)

Plate 14

PLATE 14

STRUCTURES:

1. HIPPOCAMPUS
2. FIMBRIA
3. ALVEUS
4. PINEAL BODY
5. POSTERIOR COMMISSURE
6. OPTIC TRACT
7. LGN
8. CEREBRAL PEDUNCLE
9. RHINAL FISSURE
10. LATERAL VENT.
11. CEREBRAL AQUADUCT (APPEARS WITH POSTERIOR COMM.)

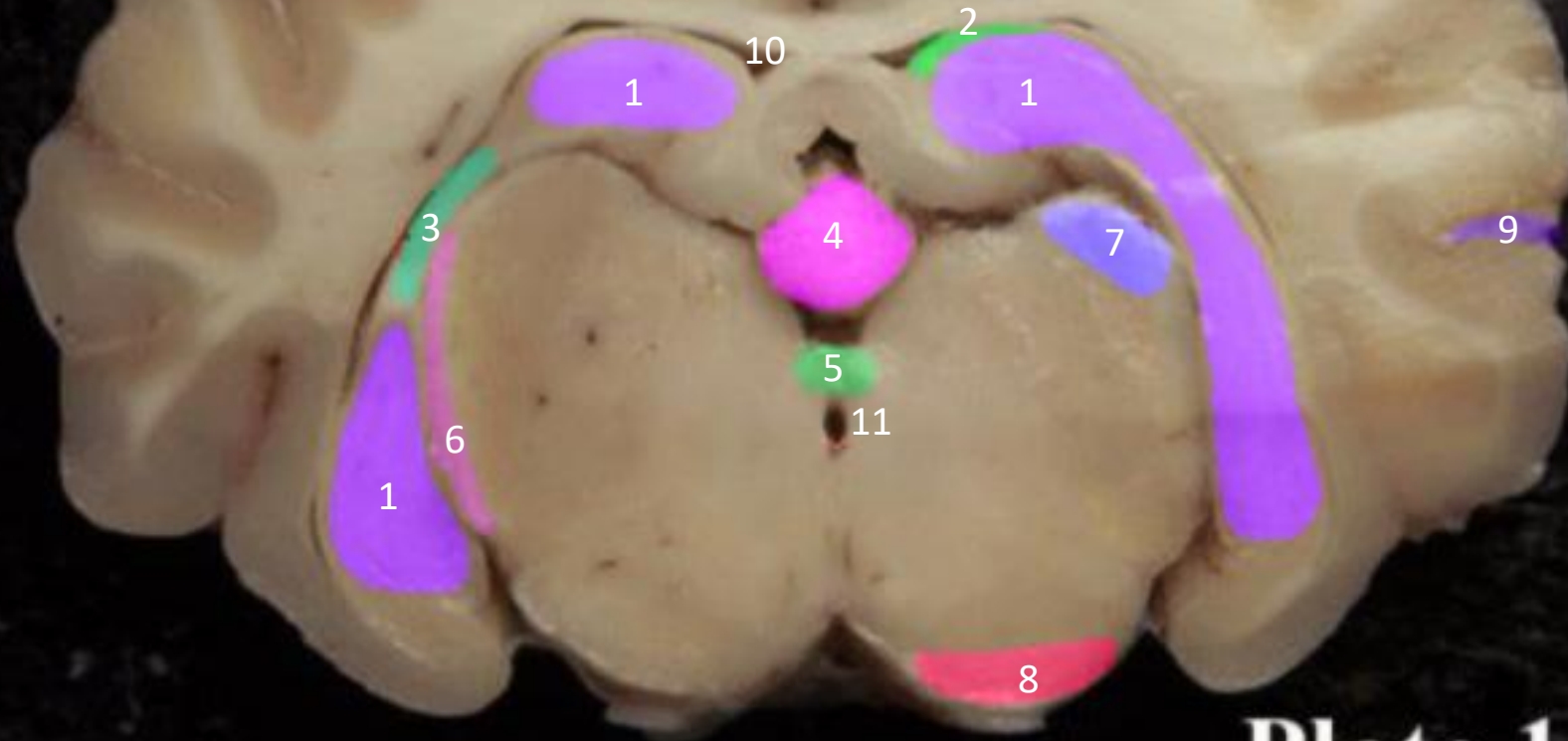

Plate 14